### GE Healthcare

# SnapShot\* Freeze Motion-corrected CCTA

CT clinical case study—cardiac CT

David Dowe, MD, FACR Medical Director, Cardiac CT Program Atlantic Medical Imaging Galloway, NJ USA

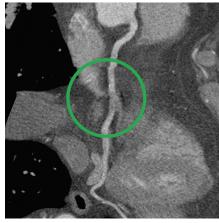



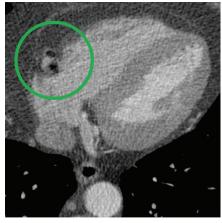

Original image

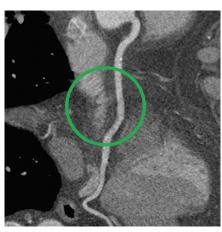

With SnapShot Freeze

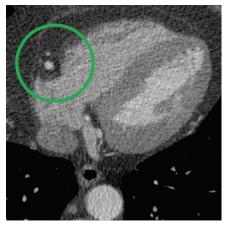

With SnapShot Freeze



## Chest pain and equivocal stress test

#### Introduction

As a pioneer in multi-detector CT (MDCT), Dr. David Dowe's clinical practice has benefited from ASiR\*\* dose-reduction technology and the increased spatial resolution of the Discovery\* CT750 HD scanner when evaluating the coronary arteries.

Based on his extensive clinical practice, Dr. Dowe recently took part in a clinical review of Cardiac CTA images created using the SnapShot Freeze option on the Discovery CT750 HD.

Evidence has shown that as heart rates rise, the motion present in the coronary artery can leave images from even the fastest CT scanners with motion-blurring artifacts. Above 75 BPM, coronary motion can be as much as 40mm/sec; equivalent to 3mm of travel in a 75ms acquisition.

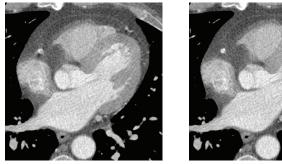

Motion correction of RCA and small obtuse marginal

#### **SnapShot Freeze corrected images**

Any patient with an increased heart rate, like emergency cases, can benefit from the fast, non-invasive results of Cardiac CT. Gaining optimal heart rate control prior to these exams is not always possible. SnapShot Freeze intelligent motion correction can help.

#### **Patient history**

54-year-old white male; no family history of CAD; high blood pressure and high cholesterol; unexplained, sub-sternal chest pain for one year; with equivocal stress test results; anxiety is likely cause of elevated heart rate.

GE Healthcare 3000 N. Grandview Blvd. Waukesha, WI 53188 U.S.A.

www.gehealthcare.com

#### Case description

Scanner:	Discovery CT750 HD
Scan type:	SnapShot Freeze
BMI:	36
HR:	72-77 BPM
Total exam time:	5.1 sec
Recon kernel:	Detail
kVp:	120
SFOV:	36
ASiR**:	20%
Type of contrast:	Isovue 370 (Ioversol)
Contrast injection rate:	6 ml/s
Total contrast amount:	90 сс

There was no dose increase as a result of using SnapShot Freeze for this patient, as adequate padding was already prescribed due to higher patient heart rate and variability.

#### Results

The scan showed mild coronary artery disease in the LAD with no stenosis. No other disease was found.

#### Dr. Dowe's comments

I was able to clear the LAD in the original image. However, viewing the same image with the motion correction from SnapShot Freeze gave me greater confidence that the RCA was indeed normal.

SnapShot Freeze greatly improves the RCA, and the visualization of smaller vessels such as the small obtuse marginal shown in these attached images. I believe SnapShot Freeze is going to have great utility in the high-heart-rate setting, and dramatically decrease the number of incomplete exams.

\*\*In clinical practice, the use of ASiR may reduce CT patient dose depending on the clinical task, patient size, anatomical location, and clinical practice. A consultation with a radiologist and a physicist should be made to determine the appropriate dose to obtain diagnostic image quality for the particular clinical task.

©2012 General Electric Company – All rights reserved

General Electric Company reserves the right to make changes in specifications and features shown herein, or discontinue the product described at any time without notice or obligation.

GE and GE Monogram are trademarks of General Electric Company.

\*Trademark of General Electric Company.

GE Healthcare, a division of General Electric Company.

