



## Respiratory motion correction with MotionFree

## Conventional Static No respiratory motion correction

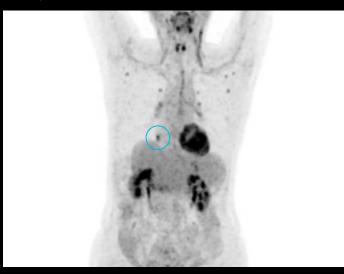

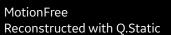

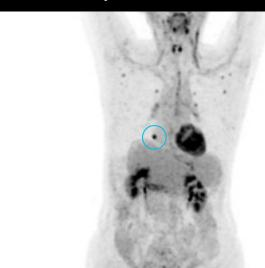

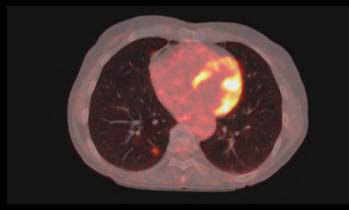

SUVmax: 4.99 Volume: 0.84 cm<sup>3</sup>

## References:

1. Kesner et al. "On transcending the impasse of respiratory motion correction applications in routine clinical imaging – a consideration of a fully automated data driven motion control framework." EJNMMI Physics. 2014; 1(8): 1-11.

2. Callahan, et al. "The clinical significance and management of lesion motion due to respiration during PET/CT scanning." Cancer Imaging. 2011; 11:224-36.

3. Kasuya, et al. "Role of respiratory-gated PET/CT for pancreatic tumors: A preliminary result." 2013; 82 (1): 69–74.

 Tonkopi, et al. "Average CT in PET studies of colorectal cancer patients with metastasis in the liver and esophageal cancer patients." Journal of Applied Clinical Medical Physics. 2010; 11(1): 217-228.

5. Osman, et al. "Respiratory motion artifacts on PET emission images obtained using CT attenuation correction on PET-CT." Eur J Nucl Med Mol Imaging. 2003; 30:603–606.

6. Beyer, et al. "Dual-modality PET/CT imaging: the effect of respiratory motion on combined image quality in clinical oncology." Eur J Nucl Med Mol Imaging. 2003; 30: 588-596.

7. Guerra, et al. "Respiratory Motion Management in PET/CT: Applications and Clinical Usefulness." Current Radiopharmaceuticals. 2017; 10 (2): 85-92.

 Walker, et al. "Evaluation of principal component analysis-based data-driven respiratory gating for positron emission tomography." Br J Radiol. 2018; 91(1085): 1-18.

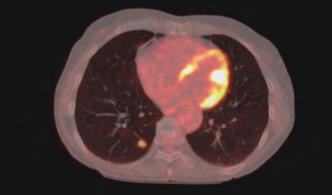

SUVmax: 6.74 Volume: 0.50 cm<sup>3</sup>

Images courtesy of Dr. Huellner, University Hospital Zurich Acquired by Discovery™ MI 5R with MotionFree enabled

9. Osman, et al. "Clinically Significant Inaccurate Localization of Lesions with PET/CT: Frequency in 300 Patients." Journal of Nuclear Medicine. 2003; 44 (2): 240-243.

 Guerra, et al. "Respiratory gated PET/CT in a European multicentre retrospective study: added diagnostic value in detection and characterization of lung lesions." Eur J Nucl Med Mol Imaging. 2012; 39: 1381–1390.

11. Riou, et al. "Integrating respiratory-gated PET-based target volume delineation in liver SBRT planning, a pilot study." Radiation Oncology. 2014; 9 (127): 1-9.

12. Crivellaro, et al. "Added diagnostic value of respiratory-gated 4D 18F-FDG PET/CT in the detection of liver lesions: a multicenter study." Eur J Nucl Med Mol Imaging. 2018; 45:102–109.

13. Grootjans, et al. "The impact of respiratory gated positron emission tomography onclinical staging and management of patients with lung cancer." Lung Cancer. 2015; 90: 217-223.

14. Revheim, et al. "Respiratory gated and prolonged acquisition 18F-FDG PET improve preoperative assessment of colorectal liver metastases." Acta Radiol. 2015; 56(4):397-403.

These results are for illustrative purposes only and represent specific customer experiences; actual results could vary depending on clinical practice and circumstances.

## © 2018 General Electric Company - All rights reserved.

GE Healthcare reserves the right to make changes in specifications and features shown herein, or discontinue the product described at any time without notice or obligation. Contact your GE Healthcare representative for the most current information. GE, the GE Monogram and Discovery are trademarks of General Electric Company. GE Healthcare, a division of General Electric Company. GE Medical Systems, Inc., doing business as GE Healthcare.

